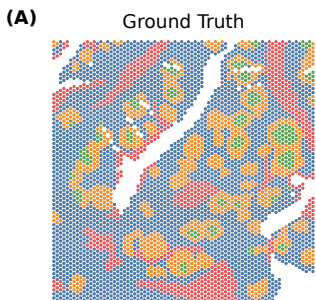




Annotation

- Tonsillar parenchyma
- Lymphoid follicle
- Germinal center
- Connective & epithelial tissue

